

Radioguided surgery with radiolabeled somatostatin analogues in neuroendocrine tumors: Case report

Sarai Morón,^{1*} Oscar Guevara,² Adriana Rosales,³ Julián Rojas.⁴

OPEN ACCESS

Citation:

Morón S, Guevara O, Rosales A, Rojas J. Radioguided surgery with radiolabeled somatostatin analogues in neuroendocrine tumors: Case report. *Rev Colomb Gastroenterol.* 2021;36(Supl.1):78-84. <https://doi.org/10.22516/25007440.604>

¹ 4th year Nuclear Medicine Resident, Fundación Universitaria Sanitas. Bogotá, Colombia.

² Hepatopancreatobiliary Surgeon, Instituto Nacional de Cancerología, Universidad Nacional de Colombia. Bogotá, Colombia.

³ Nuclear Medicine Fellow, Fundación Universitaria de Ciencias de la Salud. Bogotá, Colombia.

⁴ Nuclear Medicine Physician, Instituto Nacional de Cancerología. Bogotá, Colombia.

*Correspondence: Sarai Morón.
saraymoron@gmail.com

Received: 26/06/20

Accepted: 23/09/20



Abstract

Introduction: The best treatment for neuroendocrine tumors is complete resection of the tumor, lymph nodes, and even distant metastases in selected cases. Sometimes, the primary tumor is small and difficult to detect before surgery, or its relapses may be difficult to locate in the fibrosis field due to previous surgeries or treatments. Although radioguided surgery allows for additional intraoperative localization, it has yet to be widely used in neuroendocrine tumors. **Case report:** A 59-year-old patient with a history of atypical resection of duodenum and pancreas due to grade 2 neuroendocrine tumor of the duodenum one year earlier. On 68Ga-DOTANOC PET/CT, a node with somatostatin receptor overexpression was found in the mesentery, with no other distant lesions. Due to the surgical history and the difficulty in visualizing the lesion on anatomical images (MRI), it was decided to perform the radioguided surgery. During the preoperative period, 15 mCi of ^{99m}Tc-HYNIC-TOC were administered verifying good uptake in the ganglion. Following the initial dissection, a gamma probe was used, detecting 5 times more activity in the ganglion than in adjacent tissues, allowing for localization and resection. The patient's progress was satisfactory, and one year later there is no evidence of relapse. **Conclusion:** Although radioguided surgery is not commonly used in the intraoperative location of neuroendocrine tumors, it is a viable option in some situations, such as the one presented here, because it allows for intraoperative detection and full resection.

Keywords

Neuroendocrine Tumors; Nuclear Medicine; Radioguided Surgery; Positron Emission Tomography.

INTRODUCTION

Neuroendocrine tumors (NETs) are a heterogeneous group of neoplasms originating from neuroendocrine cells. Most NETs overexpress somatostatin receptors, mainly types 2 and 5 (1). The European Neuroendocrine Tumor Society (ENETS) recommends, when feasible, curative surgery with removal of the primary tumor, regional lymph nodes and liver metastases (2).

However, recurrent laparotomies lead to multiple adhesions and anatomical alterations, making it difficult for surgeons to differentiate scar or inflammatory tissue from malignant tissue. The successful use of radioguided surgery (RGS) in other surgical procedures, such as sentinel node, thyroid cancer and parathyroid adenoma detection, has led to propose the use of RGS in the management of NETs (3).

Surgical intervention in patients with gastroenteropancreatic NETs can be challenging in several clinical settings.

On the one hand, some patients may have small tumors that are difficult to localize during surgical exploration (4). On the other, preoperative localization may be based only on functional imaging findings, without these tumors being localized in conventional imaging studies (computed tomography [CT], ultrasound, magnetic resonance imaging [MRI]). Localization of lesions can be difficult in sites such as the mesenteric root and the retroperitoneum (5).

However, the introduction of preoperative hybrid imaging techniques (single photon-emission computed tomography/computed tomography [SPECT/CT] or positron emission tomography/computed tomography [PET/CT]) has further improved the accuracy of CRG techniques, leading to

the resection of small primary tumors, residual tumors, loco or regional relapses and distant recurrences (6).

Since this is an innovative technique, the clinical case of a patient with a NET treated at the Instituto Nacional de Cancerología (National Cancer Institute) in Bogota, Colombia, is described (Figure 1). Most of the CARE guidelines were followed in the description of this case report (7).

CLINICAL CASE

The following is the case of a 59-year-old patient who experienced two digestive bleeding episodes, one in June 2015 and the other in February 2017. In both episodes, an

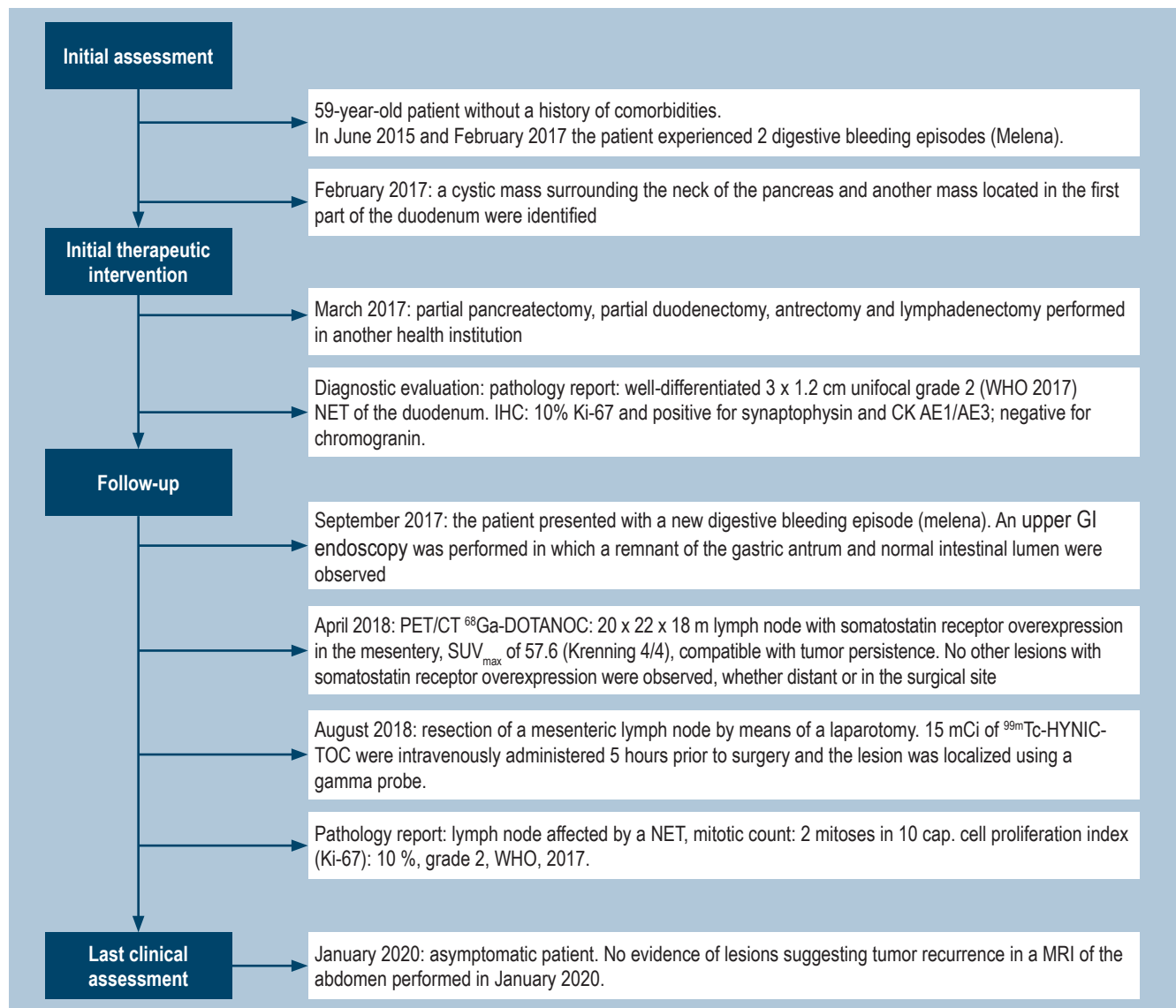

Figure 1. Flowchart of the evolution of the patient's clinical condition.

ulcer in the third part of the duodenum was observed by means of an upper gastrointestinal endoscopy; however, performing a biopsy was not possible in both procedures. In February 2017, a 44 x 32 mm cystic mass without contrast enhancement and partially surrounding the neck of the pancreas, and a 26 x 15 mm mass with arterial phase mild enhancement in the lumen of the first part of the duodenum were identified in an abdominal CT scan performed in another health institution. In March 2017, the patient underwent a partial pancreatectomy, a partial duodenectomy, an antrectomy and a lymphadenectomy in another health institution. The following findings were informed in the pathology report: a 3 x 1.2 cm well differentiated grade 2 (World Health Organization [WHO], 2017), unifocal duodenal NET with involvement up to the muscularis propria, without lymphovascular or perineural invasion, with a 1 x 10 cap mitotic index; negative resection margins, immunohistochemistry (IHC): Ki-67 of 10 % and positive for synaptophysin and cytokeratin (CK) AE1/AE3; negative for chromogranin.

In September 2017, the patient presented with another digestive bleeding episode (melena), so a new upper GI endoscopy was performed in which patchy erythematous mucosa in the fundus and the body of the stomach, rem-

nant of the gastric antrum and normal intestinal lumen were observed. In October 2017, the patient underwent a somatostatin receptor scintigraphy in another health institution and in which an uptake in the right paramedian mesogastrium, Krenning 3/4, positive for somatostatin receptor overexpression, and suggestive of tumor recurrence was reported. Therefore, a ^{68}Ga -DOTANOC (3.5 mCi) PET/CT was performed (**Figure 2**) in April 2018, which allowed finding a 20 x 22 x 18 lymph node with somatostatin receptor overexpression in the mesentery, above the third part of the duodenum, and maximum standardized uptake value (SUVmax) of 57.6 (Krenning 4/4), compatible with tumor persistence. No other lesions with somatostatin receptor overexpression were observed, whether distant or in the surgical site.

Since the CT scan of the abdomen performed in September 2017 did not show the node as it was not readily visible and given the uncertainty of the postoperative anatomy or the type of digestive reconstruction the patient had, a RGS was scheduled after discussing the case with the NETs multidisciplinary board.

In August 2018, the patient underwent a laparotomy in which a mesenteric lymph node was resected. The patient was intravenously administered 15 mCi of metastable tech-

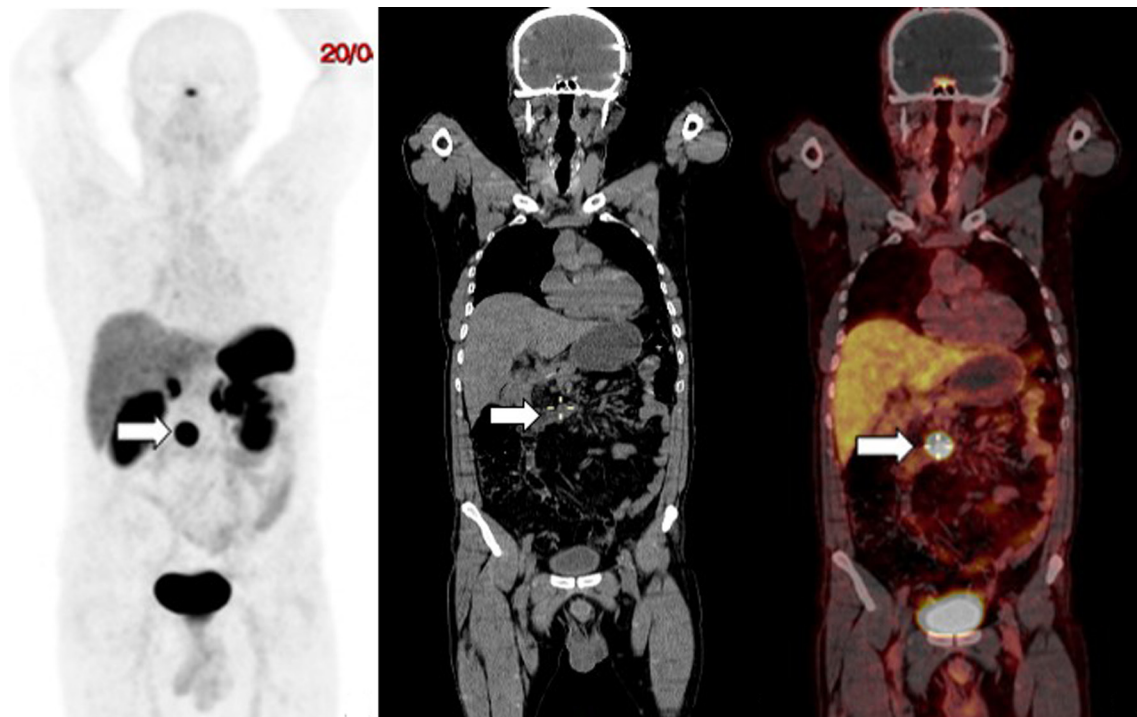

Figure 2. 59-year-old patient with a duodenal NET. The ^{68}Ga -DOTANOC PET/CT showed a 20 x 22 x 18 lymph node with somatostatin receptor overexpression located in the mesentery (arrows), above the third part of the duodenum with a SUVmax of 57.6 (Krenning 4/4). **A.** Maximal intensity image. **B.** Low-dose CT coronal view. **C.** PET/CT fusion image.

netium-99-hydrazinonicotinyl-Tyr3-octreotide (^{99m}Tc -HYNIC-TOC) 5 hours before surgery (**Figure 3**) and the lesion was localized using a gamma probe. The following intraoperative findings were reported: a 2 cm mesenteric lymph node with an activity of 3052 counts, as recorded by the gamma probe. The activity in the tissue adjacent to the lesion was less than 700 counts (**Figure 4**). The pathology report confirmed the presence of a lymph node affected by a grade 2 (WHO, 2017) NET, mitotic count: 2 mitoses in 10 cap; cell proliferation index (Ki-67): 10%.

After the RGS, the patient continued to attend follow-up visits in the oncologic endocrinology and gastroenterology services of the institution. The patient was last assessed, at the time of writing this report, in January 2020, where no evidence of lesions suggesting tumor recurrence was observed in a MRI of the abdomen performed in the same month. Currently, the patient is asymptomatic.

DISCUSSION

The incidence of gastroenteropancreatic NETs has increased to approximately 7.8 cases per 100 000 persons each year, while a prevalence of approximately 35 cases per 100 000 persons has been described (8).

Surgical resection is the best curative treatment option for patients with early stage NETs. Complete removal of the tumor is an important prognostic factor in patients with gastroenteropancreatic NETs (9), as it improves their quality of life and reduces the incidence of metastases. For this reason, achieving R0 or R1 resection has been associated with better survival outcomes (3).

Likewise, determining both the extent of the tumor (localization and metastasis) and the location of the primary tumor is essential in the management of NETs. Certain locations, such as the small bowel, may be associated with multicentricity and special attention must be paid to ensure an adequate resection (10). Intraoperative localization can be achieved using traditional surgical, radiological and endoscopic techniques, including palpation, endoscopic marking and intraoperative ultrasound (11).

In addition, NETs can also be detected with RGS techniques using radiotracers and a gamma detection probe (11). The radiopharmaceutical is administered preoperatively or intraoperatively, and the gamma probe is used to detect the primary tumor, lymph node involvement or metastatic disease (12).

CRG has shown to be useful in the management of NETs in the detection of both occult and small tumors (1). This technique allows optimizing the identification and com-

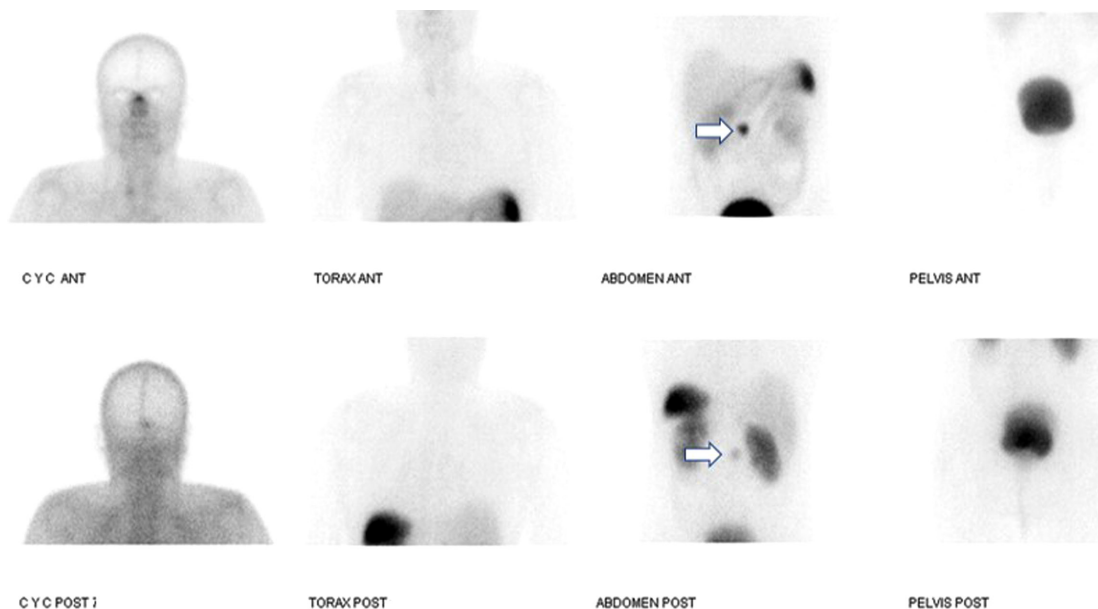

Figure 3. ^{99m}Tc -HYNIC-TOC somatostatin receptor scintigraphy performed on the day of the surgery. Uptake in the mesogastrium (arrows), which corresponds to a lymph node with somatostatin receptor overexpression (Krenning 4/4) and that had already been identified in a ^{68}Ga -DOTANOC PET/CT.

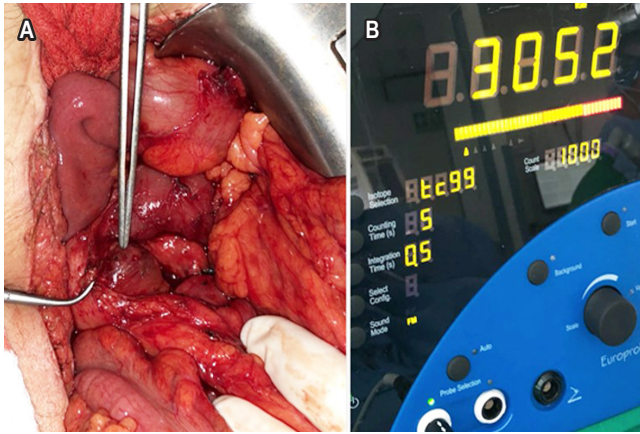

Figure 4. A. Successful radiolocalization of mesenteric adenopathy. B. Gamma probe that was used.

plete surgical resection of all possible areas affected by the tumor (13). In the context of tumor or lymph node relapse, cancer staging, using functional imaging with ^{68}Ga -DOTA peptide PET/CT, must be performed in all patients prior to conducting RGS, as it assesses somatostatin receptor expression, the extent of the disease, and whether it is localized or it is a case of distant metastases. Patients with small tumors or with tumors located in difficult access sites are considered to be ideal candidates for RGS resection. In the case of our patient, in which the primary tumor had already been resected and in which no involvement by other lesion was evidenced on ^{99}Tc -HYNIC-TOC scintigraphy and ^{68}Ga -DOTA peptide PET/CT scintigraphy, the affected lymph node was resected, taking into account its location in the root of the mesentery, which makes it difficult to perform a lymphadenectomy. Lymphadenectomies of periduodenal lymph nodes are indicated during resection of the primary tumor.

RGS, together with PET/CT, are nuclear medicine procedures that had experienced a significant growth in the last 25 years. The term RGS comprises a set of pre-, intra- and postoperative techniques, whose main feature is the injection of a radiopharmaceutical associated with the intraoperative use of a portable radioactivity counting probe (known as gamma probe) that allows surgeons to identify and remove target tissues that accumulate radioactivity (6). This gamma probe provides visual and audible feedback of the radioactivity count rate (range: 0-25 000 counts per second [cps]) as the tumor is approached by the surgeon (9).

A tumor cps/background cps ratio of at least 1.5 is required to confirm the location of the lesion using an intraoperative gamma probe (5). In our case, this ratio was 4.3, so the lymph node was successfully located.

Gamma probe scanning has identified 57% more NET lesions compared to manual scanning by the surgeon; likewise, it allows identifying lesions between 0.5 and 1 cm with high efficiency (5). Therefore, gamma probes have a high degree of specificity and they can be used to help surgeons locate small tumor lesions that are difficult to detect with the naked eye (9).

One of the largest studies, conducted in 44 patients (22 of gastrointestinal origin) and in which Gallium Ga 68-DOTATATE was used, found a sensitivity of 90 % and specificity of 25 % with a tumor/neighbor tissue ratio of 2.5, while with a ratio of 16, the sensitivity decreased to 54 %, but the specificity increased to 81 % (4).

RGS with radiolabeled somatostatin analogues is available with different radiotracers such as ^{111}In -pentetreotide, ^{99}mTc -somatostatin analogues and ^{68}Ga -somatostatin analogues (13); the latter with a higher detection rate because it has higher emission energy. The detection rate is 94% (3), which is higher compared to the other radiotracers. However, ^{68}Ga -somatostatin analogues are not yet available in our country.

^{99}mTc -HYNICTOC, a somatostatin analogue, was used in the case described here. This radiopharmaceutical was developed by Behé & Maecke (14) in 2000; it has appropriate clinical characteristics such as high and specific affinity for somatostatin receptors, good biodistribution, renal excretion, low radiation exposure, availability and cost-effectiveness. Besides high quality images, this radiotracer provides the possibility of an earlier diagnosis (images at 10 minutes-4 hours) (1). The use of this radiopharmaceutical is scarcely reported in the literature, with only 9 cases in which it was used in the small intestine (1), so it is worth noting its usefulness.

RGS radiolabeled somatostatin receptor analogs allowed for the successful resection of a mesenteric adenomegaly in our patient. However, there are other factors associated with successful resection, including appropriate preoperative diagnosis to localize tumor sites, adequate exposure of the lesion during surgery, and the performance of the gamma probe in detecting the lesion (13).

In cases where performing RGS is not possible due to its unavailability, surgeons use manual palpation or intraoperative ultrasound to identify small lesions; however, proper detection can be challenging even if skilled surgeons are in charge, due to the millimeter size of such lesions and the fact they are found in multiple locations in a single patient. Although many more studies are still required, further analysis is needed to shed light on the performance of RGS, whether it increases the number of resections or not, and how it affects the surgical procedure, as well as the survival of these patients (15).

In the future, prospective studies conducted with larger cohorts will address the efficacy of RGS in minimizing symptoms, its impact on quality of life and overall survival, as well as its intra- or perioperative risk (3). In the long term, follow-up and comparison with patients with similar characteristics and in which RGS was performed are required to determine if this therapeutic approach reduces the rate of persistent or recurrent disease in patients with NETs (4). Given the low frequency of these NET presentations, conducting a randomized clinical trial is impractical.

In patients with these diseases, multidisciplinary discussion of the cases is important to look for the best diagnostic and therapeutic options; likewise, this type of treatments must be ensured in health centers with the expertise and

resources necessary for their implementation, as it is the case of our institution. In the case described here, the interaction between different services was of great importance to achieve the complete resection of the lesion.

CONCLUSION

RGS is a feasible technique that allows locating NETs; besides it can detect more lesions and of smaller size compared to preoperative imaging tests and palpation by the surgeon. ^{99m}Tc -HYNICTOC is a useful radiopharmaceutical in the intraoperative localization of intestinal NETs that, despite being scarcely described in the literature, becomes a good alternative to identify the location of these tumors.

REFERENCES

- García-Talavera P, Ruano R, Rioja ME, Cordero JM, Razola P, Vidal-Sicart S. Cirugía radioguiada de tumores neuroendocrinos. Revisión de la literatura. *Rev Esp Med Nucl Imagen Mol.* 2014;33(6):358-65. <https://doi.org/10.1016/j.remnm.2014.07.004>
- Niederle B, Pape UF, Costa F, Gross D, Kelestimir F, Knigge U, Öberg K, Pavel M, Perren A, Toumpanakis C, O'Connor J, O'Toole D, Krenning E, Reed N, Kianmanesh R; Vienna Consensus Conference participants. ENETS Consensus Guidelines Update for Neuroendocrine Neoplasms of the Jejunum and Ileum. *Neuroendocrinology.* 2016;103(2):125-38. <https://doi.org/10.1159/000443170>
- Kaemmerer D, Prasad V, Daffner W, Haugvik SP, Senftleben S, Baum RP, Hommann M. Radioguided surgery in neuroendocrine tumors using Ga-68-labeled somatostatin analogs: a pilot study. *Clin Nucl Med.* 2012;37(2):142-7. <https://doi.org/10.1097/RLU.0b013e3182291de8>
- El Lakis M, Gianakou A, Nockel P, Wiseman D, Tirosh A, Quezado MA, Patel D, Nilubol N, Pacak K, Sadowski SM, Kebebew E. Radioguided Surgery With Gallium 68 Dotatate for Patients With Neuroendocrine Tumors. *JAMA Surg.* 2019;154(1):40-45. <https://doi.org/10.1001/jamasurg.2018.3475>
- Gulec SA, Baum R. Radio-guided surgery in neuroendocrine tumors. *J Surg Oncol.* 2007;96(4):309-15. <https://doi.org/10.1002/jso.20868>
- Valdés Olmos RA, Vidal-Sicart S, Manca G, Mariani G, León-Ramírez LF, Rubello D, Giammarile F. Advances in radioguided surgery in oncology. *QJ Nucl Med Mol Imaging.* 2017;61(3):247-70. <https://doi.org/10.23736/S1824-4785.17.02995-8>
- Gagnier JJ, Kienle G, Altman DG, Moher D, Sox H, Riley D; CARE Group*. The CARE Guidelines: Consensus-based Clinical Case Reporting Guideline Development. *Glob Adv Health Med.* 2013;2(5):38-43. <https://doi.org/10.7453/gahmj.2013.008>
- Tsikitis VL, Wertheim BC, Guerrero MA. Trends of incidence and survival of gastrointestinal neuroendocrine tumors in the United States: a seer analysis. *J Cancer.* 2012;3:292-302. <https://doi.org/10.7150/jca.4502>
- Sadowski SM, Millo C, Neychev V, Aufforth R, Keutgen X, Glanville J, Alimchandani M, Nilubol N, Herscovitch P, Quezado M, Kebebew E. Feasibility of Radio-Guided Surgery with ^{68}Ga -DOTATATE in Patients with Gastro-Entero-Pancreatic Neuroendocrine Tumors. *Ann Surg Oncol.* 2015;22 Suppl 3(Suppl 3):S676-82. <https://doi.org/10.1245/s10434-015-4857-9>
- Makridis C, Öberg K, Juhlin C, Rastad J, Johansson H, Lörelius LE, Akerström G. Surgical treatment of mid-gut carcinoid tumors. *World J Surg.* 1990;14(3):377-83; discussion 384-5. <https://doi.org/10.1007/BF01658532>
- Adams S, Baum RP, Hertel A, Wenisch HJ, Staib-Sebler E, Herrmann G, Encke A, Hör G. Intraoperative gamma probe detection of neuroendocrine tumors. *J Nucl Med.* 1998;39(7):1155-60.
- Baum RP, Sandrucci S, Adams S. Radioguided Surgery of Neuroendocrine Tumors. En: Mariani G, Giuliano AE, Strauss HW (editores). *Radioguided Surgery: A Comprehensive Team Approach.* 1.ª edición. Nueva York: Springer; 2008. p. 252-61. https://doi.org/10.1007/978-0-387-38327-9_24
- Hall NC, Bluemel C, Vidal-Sicart S, Povoski SP. Radioguided Surgery for Gastroenteropancreatic Neuroendocrine Tumors. En: Herrmann K, Nieweg O, Povoski SP (editores). *Radioguided Surgery: Current Applications and Innovative Directions in Clinical Practice.*

- 1.ª edición. Nueva York: Springer; 2016. p. 299-311.
https://doi.org/10.1007/978-3-319-26051-8_19
14. Bangard M, Béhé M, Guhlke S, Otte R, Bender H, Maecke HR, Biersack HJ. Detection of somatostatin receptor-positive tumours using the new ^{99m}Tc-tricine-HYNIC-D-Phe1-Tyr3-octreotide: first results in patients and comparison with ¹¹¹In-DTPA-D-Phe1-octreotide. *Eur J Nucl Med.* 2000;27(6):628-37.
<https://doi.org/10.1007/s002590050556>
15. Ambrosini V, Fanti S. Radioguided surgery with ⁶⁸Ga-DOTATATE for patients with neuroendocrine tumors. *Hepatobiliary Surg Nutr.* 2020;9(1):67-69.
<https://doi.org/10.21037/hbsn.2019.06.04>